## Massive Pericardial Effusion as a Presentation of Hypothyroidism

*Fabricio Zuniga, Barbara Lopez, Debby Crosley, Salim Surani.*

A 46 year-old Hispanic female with no past medical history, and no history of trauma presented to the hospital with complaints of shortness of breath worsening gradually over past two months. The patient's physical examination was remarkable for diminished heart sounds at auscultation. A complete blood count chemistry was within normal limit. Collagen vascular profile was negative. A chest x-ray revealed enlarged cardiac silhouette suggestive of pericardial effusion (**Figure 1**). A computed tomography (CT) scan of chest showed massive pericardial effusion as shown in **Figure 2**. A 2D-echocardiogram confirmed the massive pericardial effusion without any evidence of right ventricular collapse. Pericardiocentesis was performed draining 2800 ml of straw-colored fluid. Cultures and cytology of the pericardial fluid were negative. Additional blood workup revealed an elevated thyroid stimulating hormone level. The patient was started on thyroid replacement therapy and had an uneventful recovery.

**FIGURE 1.** CHEST RADIOGRAPH REVEALING A LARGE PERICARDIAL EFFUSION.



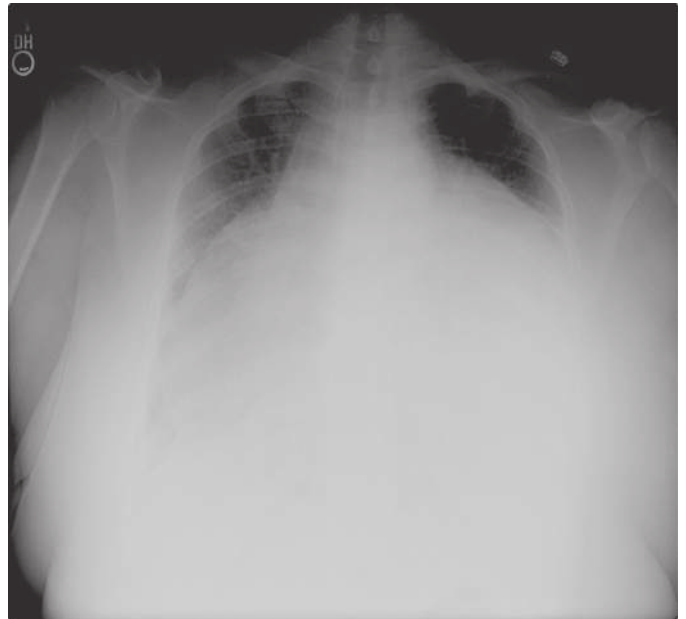

**FIGURE 2.** CT SCAN OF CHEST CONFIRMS THE PRESENCE OF A LARGE PERICARDIAL EFFUSION.




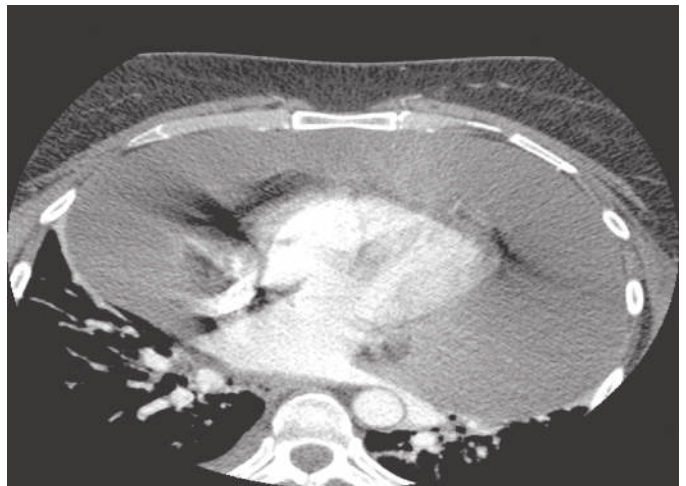

---

From Christus Spohn Hospital Family Medicine Program, Corpus Christi (Drs. Fabricio Zuniga, Barbara Lopez, Debby Crosley) and Texas A&M University, Corpus Christi (Dr. Salim Surani)

**Correspondence address:**

Salim Surani, MD  
613 Elizabeth Street, suite 813  
Corpus Christi, Texas 78404  
Email: srsurani@hotmail.com